

Subarachnoid Hemorrhage Presenting with Second-Degree Type I Sinoatrial Exit Block: A Case Report

Pramod Theetha Kariyanna¹, Ruchi Yadav¹, Vivek Yadav², Samuel Apple¹, Naseem A. Hossain¹, Neema Jayachamarajapura Onkaramurthy³, Apoorva Jayarangaiah⁴, Ayesha Saad¹, Isabel M. McFarlane^{1,*}

 ¹Division of Cardiovascular Disease and Department of Internal Medicine, State University of New York, Downstate Medical Center, Brooklyn, New York, USA
²Department of Internal Medicine, Brookdale University Hospital and Medical Center, 1 Brookdale Plaza, Brooklyn, New York- 11212, USA
³Department of Internal Medicine, Columbia College of Physicians and Surgeons, NYC Health and Hospitals/Harlem Hospital Center, New York 10037, USA
⁴Department of Internal Medicine, Albert Einstein College of Medicine, NYC Health and Hospitals/Jacobi Medical Center, Bronx, New York-10461, USA
*Corresponding author: Isabel.McFarlane@downstate.edu

Received May 14, 2020; Revised June 16, 2020; Accepted June 22, 2020

Abstract The understanding of neural regulation of the cardiovascular function and the implications of a "Heart-Brain Axis "has been a topic of interest for clinicians for many years. Electrocardiographic (ECG) and structural cardiac changes, ranging from mild, asymptomatic, transient alteration in cardiovascular function to severe, irreversible, and potentially life-threatening injury, can actually be a manifestation of several neurological disorders. When managing cardiac disorders, a high index of clinical suspicion, detailed history-taking and physical examination skills, and an extensive workup that covers both cardiac and non-cardiac causes should be utilized. It is important to consider that cardiovascular dysfunction of an underlying neurological etiology may lead to difficulty in diagnosing and optimizing treatment of the latter. We report the case of a middle-aged female with the chief complaint of syncope preceded by a headache with no focal neurological deficits, originally diagnosed with- and whose syncope was attributed to sinus bradycardia and type I sinoatrial (SA) exit block on ECG. Subsequently, when the patient became altered, however, computer tomography (CT) angiography revealed subarachnoid hemorrhage (SAH) with middle cerebral artery aneurysm. This presentation emphasizes the importance of tabulating neurological injury as one of the differential diagnoses while managing ECG changes in cardiovascular disease (CVD), as missing and delaying the former can result in disastrous consequences.

Keywords: subarachnoid hemorrhage (SAH), electrocardiography (ECG), type 1 sinoatrial (SA) exit block, syncope, neurological injury, heart brain axis

Cite This Article: Pramod Theetha Kariyanna, Ruchi Yadav, Vivek Yadav, Samuel Apple, Naseem A. Hossain, Neema Jayachamarajapura Onkaramurthy, Apoorva Jayarangaiah, Ayesha Saad, and Isabel M. McFarlane, "Subarachnoid Hemorrhage Presenting with Second-Degree Type I Sinoatrial Exit Block: A Case Report." *American Journal of Medical Case Reports*, vol. 8, no. 10 (2020): 341-347. doi: 10.12691/ajmcr-8-10-6.

1. Introduction

Syncope, defined as an abrupt and transient loss of consciousness due to cerebral hypoperfusion, accounts for 1-1.5% of emergency department (ED) visits [1]. It is categorized into neurally-mediated, cardiac, and orthostatic syncope according to the underlying cause. Neurally-mediated syncope is the most common cause of syncope in the general population and has a benign course, while cardiac syncope tends to correlate with an increased mortality and morbidity [1]. One trigger that can lead to electrocardiography

(ECG) changes in patients is aneurysmal subarachnoid hemorrhage (SAH), a type of hemorrhagic stroke affecting approximately 30,000 persons per year in the United States [2,3]. ECG changes are the most studied and widely recognized abnormalities following SAH, seen in 25-90% of SAH patients [4,5,6,7,8]. In addition, rhythm and conduction abnormalities either can occur alone or in combination with other ECG changes. Several prospective and retrospective clinical studies on SAH have reported arrhythmias such as sinus bradycardia (15%), sinus tachycardia (13%), premature ventricular beats (13%), atrial fibrillation and ventricular tachycardia (2%), AV block (1.5%), and asystole (1%) [9,10,11,12,13,14]. Neurogenic heart disease is defined as the brain's effects on the heart, with underlying mechanisms including excessive catecholamine activity, acute stressors, autonomic disturbances, and reperfusion injury [15]. To the best of our knowledge, to date, there is no published literature revealing second degree type I sinoatrial (SA) exit block as a manifestation of aneurysmal SAH. Higher risk of rebleeding and related mortality is associated with a delay in the diagnosis and treatment of SAH [16]. Therefore, to avoid any catastrophic consequences, neurological injury must be considered a part of the list of potential etiological conditions causing cardiac conduction disorders.

2. Case Report

A 63-year-old African American female with a past

medical history of hypertension, asthma and hyperlipidemia presented to the emergency department with a chief complaint of syncope preceded by headache. In the ED, the patient was noted to have regained consciousness shortly after her syncopal episode, but she complained of persistent headache and dizziness. On physical examination, no focal neurologic deficits were found. Her vitals at that time showed a blood pressure of 141/82 mmHg, heart rate of 48 beats per minute, temperature of 34.5°C (94.1°F), and respiratory rate of 19 cycles per minute. Her ECG showed sinus rhythm and pauses with junctional escape beats and atrial premature contractions with a ventricular rate of 46 beats per minute (Figure 1 and Figure 2). Laboratory investigations were within normal limits (Table 1). Cardiology was consulted for management of sinus bradycardia, sinoatrial block, and junctional escape. A transvenous pacemaker was placed with good capture (Figure 3).

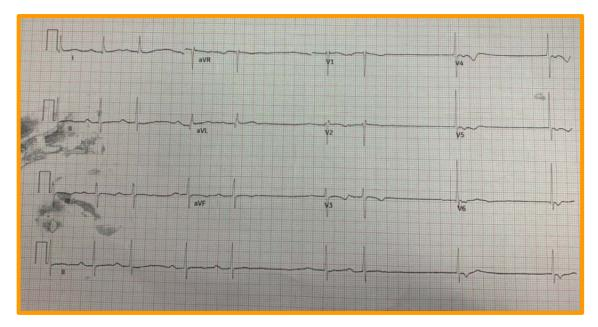

Figure 1. Electrocardiogram showing Mobitz type I sinus atrial node exit block with progression to junctional rhythm

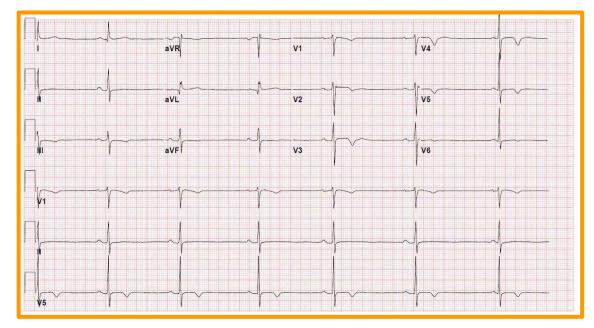

Figure 2. EKG showing sinus bradycardia

Table 1. Complete Blood Count

Lab Data	Reference Range	On Admission
COMPLETE BLOOD COUNT	Itunge	7 tunnission
White blood cell count (10x3/uL)	4.10 - 10.10	12
Neutrophils (%)	44.5 - 73.4	70.9
Lymphocytes (%)	17.8 - 42.0	19.8
Monocytes (%)	5.7 - 11.2	8.8
Eosinophils (%)	0.2 - 6.0	0.1
Basophils (%)	0.3 - 1.1	0.4
Neutrophils absolute (10x3/uL)	1.40 - 6.80	8.47
Lymphocytes absolute (10x3/uL)	1.10 - 2.90	2.37
Monocytes absolute (10x3/uL)	0.20 - 1.00	1.05
Eosinophils absolute (10x3/uL)	0.00 - 0.40	0
Basophils absolute (10x3/uL)	0.00 - 0.10	0
Red blood cells (10x6/uL)	4.33 - 5.43	4.74
Hemoglobin (g/dL)	12.9 - 16.7	13.6
Hematocrit (%)	40.0 - 47.0	40.8
Mean corpuscular volume (fL)	80.8 - 94.1	85.9
Mean corpuscular hemoglobin (pg)	27.1 - 31.2	28.7
Mean corpuscular hemoglobin conc (g/dl)	31.0 - 34.4	33.4
Red cell distribution width (%)	12.3 - 14.6	13.8
Mean platelet volume (fL)	7.9 - 11.0	8.7
Platelets (10x3/uL)	153 - 328	223
Troponin I (ng/mL)	0.012 - 0.034	0.4
P-Natriuretic Peptide (pg/mL)	11.1 - 125.0	80.7
Ferritin (ng/mL)	17.90 - 464.00	95.4
CHEMISTRY		
Glucose (mg/dL)	70 - 99	140
Blood urea nitrogen (mg/dL)	9.0 - 20.0	10
Creatine (mg/dL)	0.66 - 1.25	0.90
Sodium (mEq/L)	133 - 145	136
Potassium (mEq/L)	3.5 - 5.1	4.5
Chloride (mEq/L)	98 - 107	103
Calcium (mg/dL)	8.4 - 10.5	9.7
Anion gap (mEq/L)		13
Total Protein (g/dL)	6.3 - 8.2	8.2
Albumin (g/dL)	3.5 - 5.0	4.1
Total Bilirubin (mg/dL)	0.2 - 1.3	0.7
Aspartate transaminase (U/L)	21 - 72	37
Alanine aminotransferase (U/L)	17 - 59	40
Alkaline Phosphatase (U/L)	38.0 - 126.0	74
Serum Bicarbonate, Co2 (mEq/L)	22 - 30	23
D-dimer (ng/mL)	0 - 230	50
Troponin I	0.00-0.2	0.01

The patient was initially admitted to the critical care unit for management of the bradyarrhythmia. Soon after admission to the critical care unit, she became altered, agitated, and unable to follow commands. Neurology recommended a head CT to rule out intracranial pathology. The imaging study revealed a diffuse SAH with hydrocephalus. An emergent extra-ventricular drain was placed by Neurosurgery. The bradyarrhythmia and the altered mental status then resolved. A follow up CT angiography of the brain showed a right middle cerebral artery (MCA) aneurysm (Figure 4). She was transferred to the surgical intensive care unit for further management of her SAH and right MCA aneurysm. The patient was started on intravenous tranexamic acid, levetiracetam, and nimodipine. She underwent cerebral angiography with Neuro-interventional Radiology. Cerebral angiography showed a ruptured posterior communicating artery aneurysm (Figure 5, left image) which was subsequently embolized with coil placement (Figure 5, middle image), resulting in near-complete aneurysm occlusion and preservation of the adjacent arteries (Figure 5, right image). The patient was transferred back to the surgical intensive care unit neurologically intact with mild functional limitations.

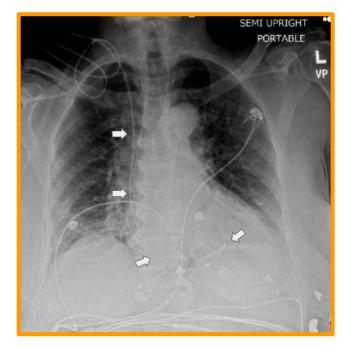

Figure 3. Portable chest X-ray showing transvenous pacer (indicated by arrows)

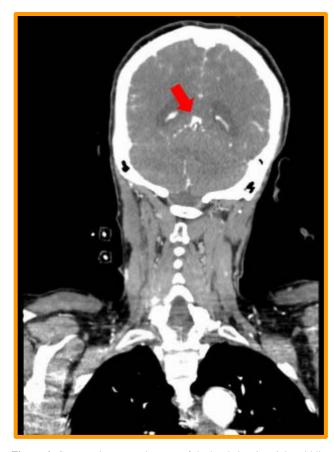

Figure 4. Computed tomography scan of the head showing right middle cerebral artery aneurysm

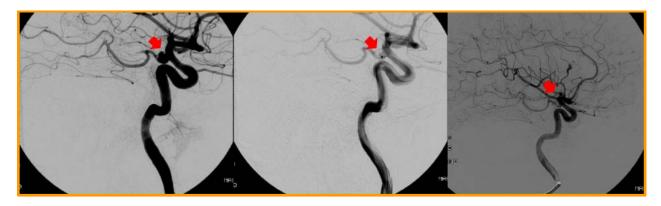

Figure 5. Cerebral angiogram showing an aneurysm in the right posterior communicating artery (left), during endovascular coil placement (middle), and complete regression of aneurysm following endovascular coil placement (right)

3. Discussion

Cardiac manifestations of SAH [17] are a well-known entity, ranging from mild ECG variability, reversible left ventricular dysfunction (Takotsubo), non-ST-elevation myocardial infarction (NSTEMI), ST-elevation myocardial infarction (STEMI), to cardiac arrest [18,19,20,21,22,23]. As per a systematic review analysis, the crude global incidence of SAH declined from 10.2 per 100 000 person-years in 1980 to 6.1 in 2010, with large variation according to region, age, and sex [24]. In the United States, the annual incidence of aneurysmal SAH is 6-16 cases per 100,000 population, with approximately 30,000 episodes occurring each year [25]. Out of all strokes, 20% are hemorrhagic, with SAH and intracerebral hemorrhage each accounting for 10% [26]. 75-85% of non-traumatic SAH is caused by ruptured cerebral aneurysms [27]. The major cardiac manifestations resulting from SAH are arrhythmias [13] (35%), myocardial injury seen as troponin elevations in the first 24 hours [28] (28%), wall motion abnormalities [29] (28%), and classic deep septal T-wave inversion or QTc prolongation on ECG [30,31]. Most of the rhythm alterations are benign, including sinus bradycardia or tachycardia; atrial fibrillation, ventricular ectopics, and junctional rhythm have also been described in SAH patients [31]. To the best of our knowledge, there has been no prior report describing SAH as the underlying cause of a second-degree type 1 SA nodal exit block; such a scenario is being reported for the first time in this case report. The possible risk factors for arrhythmia occurrence include female gender, QTc prolongation, excessive sympathetic discharge, coronary vasospasm, electrolyte disturbances, and pre-existing hypertension [32]. Life-threatening arrhythmias occur in about 5% of cases [13]. Extensive myocardial injury following SAH can result in severely depressed global cardiac function, as well as reduction particularly in the left ventricular function. This condition is known as neurogenic stunned myocardium (NMS), recently restyled as stress-related cardiomyopathy syndrome [33].

New progress in neuroanatomic studies, pathological assessments, and imaging modalities have helped illuminate the neural regulation of cardiovascular functions [34], a design that involves a complex network of cortical and subcortical brain regions [35] along with the intrinsic cardiac system. Figure 6 elucidates the role of the central nervous system (CNS) in regulating the cardiovascular system (CVS) functions.

The orbitofrontal cortex and dorsal cingulate cortex process afferent information and control efferent autonomic outflow to the CVS. The insular cortex is the main center regulating the 'Heart-Brain Axis' [36]. Some studies hypothesize that the right insula controls sympathetic actions, and when damaged, can effect ECG changes and lead to increased mortality [37,38]. Others postulate the same for the left insula [39]. The amygdala receives inhibitory inputs from the prefrontal and orbitofrontal cortices and processes them with the hypothalamus and the brain stem nuclei [40,41]. In this way, it modulates the effect of emotional stimuli on the heart [42]. The nucleus tractus solitarius (NTS), located in the posterior medulla, receives hemodynamic inputs and sends efferents to the rostral ventrolateral medulla (RVLM) and dorsal motor nucleus (DMN) of the vagus, which control the sympathetic and parasympathetic outflow, respectively, to the heart [34]. The CNS regulates the CV function through cardiomotor sympathetic and parasympathetic outflow of the autonomic nervous system (ANS) to the myocardium and cardiac conduction system [43]. In addition, there is an intrinsic cardiac nervous system, composed of interconnected ganglionated plexi in epicardial fat tissue, innervating the SA node, AV node, and pulmonary veins [44]. Oxidative stress, nitric oxide levels, and abnormal baroreceptor and chemoreceptor signals are conveyed to NTS, paraventricular nucleus, and RVLM through cardiac afferent fibers, which results in fatal arrhythmias and ischemia [45,46].

The neuronal control of the CVS undergoes major alterations in different circumstances and may contribute to progression of the underlying heart disease. Immediately after SAH, there is intense activity in the hypothalamus, insula, and brain stem, causing significant activation of sympathetic nerve endings, with release of norepinephrine [32]. In patients with SAH, repolarization abnormalities, caused by an increase in sympathetic activity in SAH, are the most common ECG finding [47]. The SA node acts as the normal pacemaker of the heart, generating action potentials that travel through the conduction system to cause myocardial contraction [48]. SA nodal exit block is a condition in which the impulse fired by the SA node is unable to reach the neighboring atrial tissue [49]. It is divided into three degrees of block, similar to AV blocks. On ECG, SA nodal exit block can be inferred from the P wave activity, but only a second degree SA block can be detected in the ED using a 12-lead ECG [50]. Second degree SA nodal exit block is of two types: type I Wenckebach and type II. Type I has a P-P interval that progressively shortens in duration until there is a dropped P wave [49].

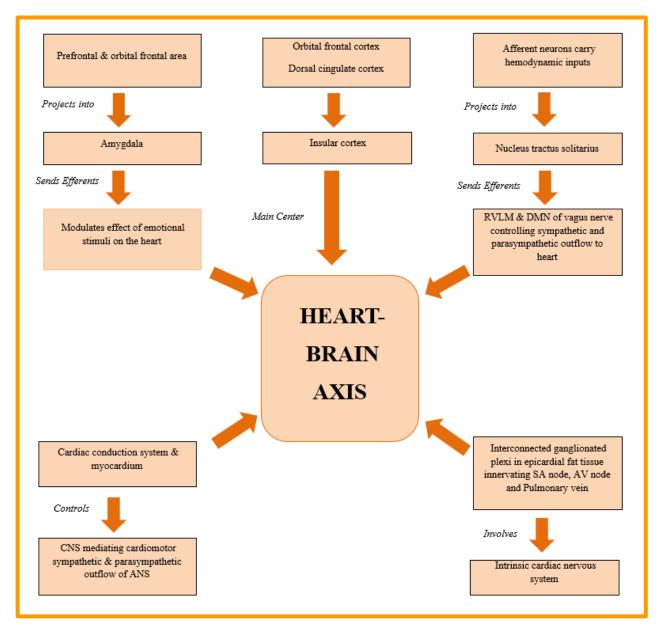

Figure 6. This flow diagram outlines the Heart-Brain Axis (Legend: RVLM- rostral ventrolateral medulla, DMN- dorsal motor nucleus, ANSautonomic nervous system, CNS- central nervous system, SA- sinus atrial, AV- atrioventricular)

At times, it can be difficult to establish neurological injury as the cause or the consequence of cardiovascular dysfunction due to the high prevalence of coexistent cardiac disorders and shared risk factors in these patients. Electrocardiographic alterations and conduction defects, both benign and fatal, are commonly seen after brain injury even without a preexisting heart disease. However, when the cardiovascular presentation of the symptoms are not correlated with their neurological cause, it can result in delayed or missed diagnosis of neurological diseases.

4. Conclusion

Between 50 to 100% of patients experience cardiac rhythm disturbances during the acute phase of SAH, but only 1-4% of patients experience a clinically significant arrhythmia. SAH is a serious condition that frequently leads to neurological impairment and death; therefore, its timely diagnosis and management is of utmost significance. The current article is an effort at consolidating the information available in an attempt to avoid errors in the diagnosis of neurological disease presenting in an atypical manner. Recently, the 'Heart-Brain Axis' concept, which acknowledges a complex network of neural regulation of cardiovascular functions, has gained much popularity. More collaborative studies and research are likely to further advance our understanding of the neural control of the cardiac tissue.

Acknowledgments

This work is supported, in part, by the efforts of Dr. Moro O. Salifu M.D., M.P.H., M.B.A., M.A.C.P., Professor and Chairman of Medicine through NIH Grant No. S21MD012474.

References

- Syncope: Evaluation and Differential Diagnosis American Family Physician. Accessed May 3, 2020. https://www.aafp.org/afp/2017/0301/p303.html.
- [2] Zacharia BE, Hickman ZL, Grobelny BT, et al. Epidemiology of aneurysmal subarachnoid hemorrhage. Neurosurg Clin N Am. 2010; 21(2): 221-233.
- [3] Lantigua H, Ortega-Gutierrez S, Schmidt JM, et al. Subarachnoid hemorrhage: who dies, and why? Crit Care. 2015; 19(1).
- [4] Zaroff JG, Rordorf GA, Newell JB, Ogilvy CS, Levinson JR. Cardiac outcome in patients with subarachnoid hemorrhage and electrocardiographic abnormalities. Neurosurgery. 1999; 44(1): 34-39; discussion 39-40.
- [5] Sommargren CE, Zaroff JG, Banki N, Drew BJ. Electrocardiographic repolarization abnormalities in subarachnoid hemorrhage. J Electrocardiol. 2002; 35 Suppl: 257-262.
- [6] Di Pasquale G, Andreoli A, Lusa AM, et al. Cardiologic complications of subarachnoid hemorrhage. J Neurosurg Sci. 1998; 42(1 Suppl 1): 33-36.
- [7] Kawasaki T, Azuma A, Sawada T, et al. Electrocardiographic score as a predictor of mortality after subarachnoid hemorrhage. Circ J Off J Jpn Circ Soc. 2002; 66(6): 567-570.
- [8] Rose JJ, Vanhecke TE, McCullough PA. Subarachnoid hemorrhage with neurocardiogenic stunning. Rev Cardiovasc Med. 2010; 11(4): 254-263.
- [9] High-degree atrioventricular block with superimposed sinoatrial node exit block secondary to increased intracranial pressure. Shm Abstracts. Accessed May 3, 2020. https://www.shmabstracts.com/abstract/high-degreeatrioventricular-block-with-superimposed-sinoatrial-node-exitblock-secondary-to-increased-intracranial-pressure/.
- [10] Di Pasquale G, Pinelli G, Andreoli A, Manini G, Grazi P, Tognetti F. Holter detection of cardiac arrhythmias in intracranial subarachnoid hemorrhage. Am J Cardiol. 1987; 59(6): 596-600.
- [11] Andreoli A, di Pasquale G, Pinelli G, Grazi P, Tognetti F, Testa C. Subarachnoid hemorrhage: frequency and severity of cardiac arrhythmias. A survey of 70 cases studied in the acute phase. Stroke. 1987; 18(3): 558-564.
- [12] Estañol Vidal B, Badui Dergal E, Cesarman E, et al. Cardiac arrhythmias associated with subarachnoid hemorrhage: prospective study. Neurosurgery. 1979; 5(6): 675-680.
- [13] Solenski NJ, Haley EC, Kassell NF, et al. Medical complications of aneurysmal subarachnoid hemorrhage: a report of the multicenter, cooperative aneurysm study. Participants of the Multicenter Cooperative Aneurysm Study. Crit Care Med. 1995; 23(6): 1007-1017.
- [14] Estanol BV, Loyo MV, Mateos JH, Foyo E, Cornejo A, Guevara J. Cardiac arrhythmias in experimental subarachnoid hemorrhage. Stroke. 1977; 8(4): 440-449.
- [15] Samuels Martin A. The Brain-Heart Connection. Circulation. 2007; 116(1): 77-84.
- [16] Schievink WI. Intracranial Aneurysms. N Engl J Med. 1997; 336(1): 28-40.
- [17] Ahmadian A, Mizzi A, Banasiak M, et al. Cardiac manifestations of subarachnoid hemorrhage. Heart Lung Vessels. 2013; 5(3): 168-178.
- [18] Davies KR, Gelb AW, Manninen PH, Boughner DR, Bisnaire D. Cardiac function in aneurysmal subarachnoid haemorrhage: a study of electrocardiographic and echocardiographic abnormalities. Br J Anaesth. 1991; 67(1): 58-63.
- [19] Galasko GI, Dubowitz M, Senior R. Subarachnoid haemorrhage presenting as acute myocardial infarction with electromechanical dissociation arrest. Heart Br Card Soc. 2001; 86(3): 340.
- [20] Horowitz MB, Willet D, Keffer J. The use of cardiac troponin-I (cTnI) to determine the incidence of myocardial ischemia and injury in patients with aneurysmal and presumed aneurysmal subarachnoid hemorrhage. Acta Neurochir (Wien). 1998; 140(1): 87-93.
- [21] Marion DW, Segal R, Thompson ME. Subarachnoid hemorrhage and the heart. Neurosurgery. 1986; 18(1): 101-106.
- [22] Rahimi AR, Katayama M, Mills J. Cerebral hemorrhage: precipitating event for a tako-tsubo-like cardiomyopathy? Clin Cardiol. 2008; 31(6): 275-280.

- [23] Sakamoto H, Nishimura H, Imataka K, Ieki K, Horie T, Fujii J. Abnormal Q wave, ST-segment elevation, T-wave inversion, and widespread focal myocytolysis associated with subarachnoid hemorrhage. Jpn Circ J. 1996; 60(4): 254-257.
- [24] Etminan N, Chang H-S, Hackenberg K, et al. Worldwide Incidence of Aneurysmal Subarachnoid Hemorrhage According to Region, Time Period, Blood Pressure, and Smoking Prevalence in the Population: A Systematic Review and Meta-analysis. JAMA Neurol. 2019; 76(5): 588-597.
- [25] What is the annual incidence of subarachnoid hemorrhage (SAH) in the US? Accessed May 4, 2020. https://www.medscape.com/answers/1164341-45690/what-is-theannual-incidence-of-subarachnoid-hemorrhage-sah-in-the-us.
- [26] An SJ, Kim TJ, Yoon B-W. Epidemiology, Risk Factors, and Clinical Features of Intracerebral Hemorrhage: An Update. J Stroke. 2017; 19(1): 3-10.
- [27] van Gijn J, Rinkel GJ. Subarachnoid haemorrhage: diagnosis, causes and management. Brain J Neurol. 2001; 124(Pt 2): 249-278.
- [28] Deibert E, Barzilai B, Braverman AC, et al. Clinical significance of elevated troponin I levels in patients with nontraumatic subarachnoid hemorrhage. J Neurosurg. 2003; 98(4): 741-746.
- [29] Banki N, Kopelnik A, Tung P, et al. Prospective analysis of prevalence, distribution, and rate of recovery of left ventricular systolic dysfunction in patients with subarachnoid hemorrhage. J Neurosurg. 2006; 105(1): 15-20.
- [30] Cardiac Complications from Subarachnoid Hemorrhage. Accessed May 4, 2020. http://www.emra.org/emresident/article/subarachnoidhemorrhage/.
- [31] Katsanos AH, Korantzopoulos P, Tsivgoulis G, Kyritsis AP, Kosmidou M, Giannopoulos S. Electrocardiographic abnormalities and cardiac arrhythmias in structural brain lesions. Int J Cardiol. 2013; 167(2): 328-334.
- [32] Manikandan S. Cardiovascular manifestations of subarachnoid haemorrhage. J Neuroanaesth Crit Care. 2017; 04(4): S38-S44.
- [33] Bybee KA, Prasad A. Stress-related cardiomyopathy syndromes. Circulation. 2008; 118(4): 397-409.
- [34] Palma J-A, Benarroch EE. Neural control of the heart: recent concepts and clinical correlations. Neurology. 2014; 83(3): 261-271.
- [35] Shivkumar K, Ajijola OA, Anand I, et al. Clinical neurocardiology defining the value of neuroscience - based cardiovascular therapeutics. J Physiol. 2016; 594(14): 3911-3954.
- [36] Verberne AJM, Owens NC. Cortical Modulation of the Cardiovascular System. Prog Neurobiol. 1998; 54(2): 149-168.
- [37] Oppenheimer SM, Gelb A, Girvin JP, Hachinski VC. Cardiovascular effects of human insular cortex stimulation. Neurology. 1992; 42(9): 1727-1732.
- [38] Meyer S, Strittmatter M, Fischer C, Georg T, Schmitz B. Lateralization in autononic dysfunction in ischemic stroke involving the insular cortex. Neuroreport. 2004; 15(2): 357-361.
- [39] Meyer S, Matthias Strittmatter DN. Left insular stroke is associated with adverse cardiac outcome. Published online May 4, 2020. Accessed May 4, 2020. https://n.neurology.org/content/leftinsular-stroke-associated-adverse-cardiac-outcome.
- [40] Barbas H. Flow of information for emotions through temporal and orbitofrontal pathways. J Anat. 2007; 211(2): 237-249.
- [41] Kim MJ, Loucks RA, Palmer AL, et al. The structural and functional connectivity of the amygdala: From normal emotion to pathological anxiety. Behav Brain Res. 2011; 223(2): 403-410.
- [42] Lane RD, McRae K, Reiman EM, Chen K, Ahern GL, Thayer JF. Neural correlates of heart rate variability during emotion. Neuro Image. 2009; 44(1): 213-222.
- [43] Tahsili-Fahadan Pouya, Geocadin Romergryko G. Heart-Brain Axis. Circ Res. 2017; 120(3): 559-572.
- [44] Armour JA, Murphy DA, Yuan B-X, MacDonald S, Hopkins DA. Gross and microscopic anatomy of the human intrinsic cardiac nervous system. Anat Rec. 1997;247(2):289-298.
- [45] Zucker Irving H. Novel Mechanisms of Sympathetic Regulation in Chronic Heart Failure. Hypertension. 2006; 48(6): 1005-1011.
- [46] Fukuda Keiichi, Kanazawa Hideaki, Aizawa Yoshiyasu, Ardell Jeffrey L., Shivkumar Kalyanam. Cardiac Innervation and Sudden Cardiac Death. Circ Res. 2015; 116(12): 2005-2019.
- [47] Sakr YL, Lim N, Amaral ACKB, et al. Relation of ECG changes to neurological outcome in patients with aneurysmal subarachnoid hemorrhage. Int J Cardiol. 2004; 96(3): 369-373.

- [48] Vetulli HM, Elizari MV, Naccarelli GV, Gonzalez MD. Cardiac automaticity: basic concepts and clinical observations. J Interv Card Electrophysiol Int J Arrhythm Pacing. 2018; 52(3): 263-270.
- [49] Kashou AH, Basit H, Chhabra L. Physiology, Sinoatrial Node (SA Node). In: StatPearls. StatPearls Publishing; 2020. Accessed May 4, 2020. http://www.ncbi.nlm.nih.gov/books/NBK459238/.



© The Author(s) 2020. This article is an open access article distributed under the terms and conditions of the Creative Commons Attribution (CC BY) license (http://creativecommons.org/licenses/by/4.0/).

[50] The Clinical Challenge of Bradycardia: Diagnosis, Evaluation, and

Education Publishing. Accessed May 4, 2020. https://www.reliasmedia.com/articles/58758-the-clinical-

Intervention | 2000-09-11 | AHC Media: Continuing Medical

 $challenge \hbox{-} of \hbox{-} brady cardia \hbox{-} diagnosis \hbox{-} evaluation \hbox{-} and \hbox{-} intervention.$