American Journal of Medical Case Reports, 2019, Vol. 7, No. 11, 297-300 Available online at http://pubs.sciepub.com/ajmcr/7/11/9 Published by Science and Education Publishing DOI:10.12691/ajmcr-7-11-9



Wellens' Syndrome in a HIV-positive Patient: A Case Report

Pramod Theetha Kariyanna¹, Denis Yusupov¹, Benjamin Ramalanjaona¹, Apoorva Jayarangaia², Mohammed Al-Sadawi¹, Isabel. M. McFarlane^{1,*}

Received July 28, 2019; Revised August 29, 2019; Accepted September 06, 2019

Abstract Patients with human immunodeficiency virus (HIV) are at higher risk for coronary artery disease, due to accelerated atherosclerosis resulting from chronic inflammation, the prevalence of cardiovascular risk factors and the side effects of highly active antiretroviral therapy (HAART). The Wellens' pattern is an electrocardiographic (ECG) finding that represents critical proximal left anterior descending (LAD) coronary artery stenosis that, that when is not promptly treated, can lead to extensive anterior wall myocardial infarction and death. Very few cases of Wellens' syndrome in HIV positive patients have been reported. We present a case of Wellens' syndrome in a 38-year-old male with HIV on HAART and hyperlipidemia, as his only traditional cardiovascular risk factor. Recognition of the characteristic biphasic T-waves in V2 and V3 on ECG in the setting of typical angina and elevated troponin levels directed the clinicians to proceed with an emergent cardiac catheterization and percutaneous coronary intervention with drug eluting stent placement in the proximal left anterior descending artery (LAD). Physicians should recognize Wellens' syndrome as it indicates critical LAD stenosis requiring intervention. HIV positive patients can present with Wellens' sign at a younger age, indicating premature coronary artery disease (CAD) in this population.

Keywords: human immunodeficiency virus, HIV, Wellens syndrome, premature coronary artery disease, biphasic T-waves, chronic inflammation, critical left anterior descending stenosis, dyslipidemia

Cite This Article: Pramod Theetha Kariyanna, Denis Yusupov, Benjamin Ramalanjaona, Apoorva Jayarangaia, Mohammed Al-Sadawi, and Isabel. M. McFarlane, "Wellens' Syndrome in a HIV-positive Patient: A Case Report." *American Journal of Medical Case Reports*, vol. 7, no. 11 (2019): 297-300. doi: 10.12691/ajmcr-7-11-9.

1. Introduction

Wellens' syndrome, also known as left anterior descending (LAD) coronary T-wave syndrome, is an electrocardiographic (ECG) pattern associated with critical, proximal LAD artery stenosis. On ECG these patients lack Q waves and significant ST-segment elevations and have normal precordial R wave progression however, demonstrate T-wave changes in the anterior chest leads with deeply inverted T-waves or biphasic T-waves. The T-wave abnormalities may persist for hours to weeks and be found in asymptomatic patients [1]. These changes, however, are associated with significant obstruction in the proximal LAD such that patients with Wellens' syndrome are at high risk for extensive anterior wall myocardial infarction and death within a few weeks after presentation [2]. Thus, identifying pathognomonic ECG changes and patients at risk for Wellens' syndrome is important because urgent coronary angiography is necessary to evaluate the utility of angioplasty or possibly coronary bypass surgery [3]. Even though total mortality in HIV infected patients has decreased in recent years, their cardiovascular disease

(CVD) mortality has significantly increased over the same period [4]. HIV infected patients are at increased risk of acute myocardial infarction, perhaps due to chronic inflammation and antiretroviral therapy side effects [5,6]. Only a few cases of Wellens' syndrome have been reported in HIV infected patients [7,8,9]. We present a case of Wellens' syndrome in a 38 year old man with HIV.

2. Case Report

A 38-year -old male with a past medical history of syphilis, HIV on HAART and hyperlipidemia presented with retrosternal chest pain, severe in intensity and non-radiating, not related to chest palpation, change in position or respiration. The patient took 162 mg of aspirin after the onset of chest pain, which improved the chest pain. His blood pressure on presentation was 1369/91 mmHg and heart rate was 74 beats per minute. Chest was clear to auscultation, first and second heart sounds were heard, no murmurs were appreciated. Initial electrocardiogram (ECG) (Figure 1) revealed normal sinus rhythm and biphasic T wave in V2-V3 leads. His hemogram and electrolytes were within normal limits. Troponin was found to be

elevated at 0.038 ng/mL and a repeat troponin level six hours later revealed 0.191 ng/ml. An ECG obtained two hours from the first one revealed resolution of the biphasic T-waves in the V3 lead (Figure 2). Patient was loaded with aspirin 325 mg, ticagrelor 600 mg and was anticoagulated with enoxaparin. An urgent cardiac catheterization revealed

hazy, ulcerated, eccentric, tubular 99% stenotic proximal left anterior descending artery lesion (Figure 3) to which balloon angioplasty followed by everolimus eluting stent was placed (Figure 4). Patient was discharged home, on dual antiplatelet therapy consisting of aspirin and ticagrelor, high intensity statin, and beta-blockers.

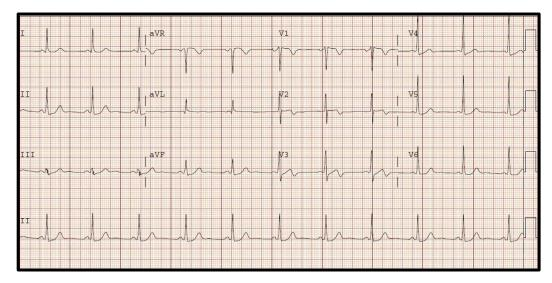

Figure 1. ECG at presentation showing normal sinus rhythm and biphasic T wave in V2-V3 leads

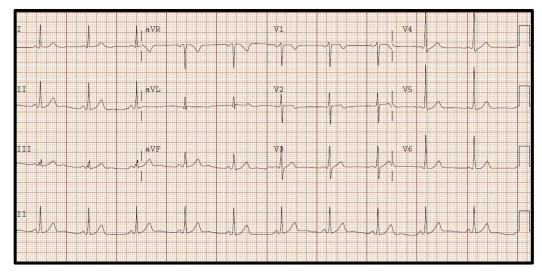

Figure 2. Repeat ECG after 2 hours showing resolution of biphasic T-waves in V3

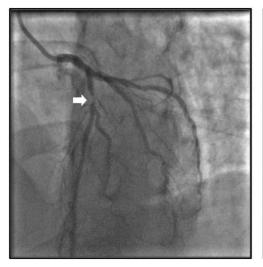

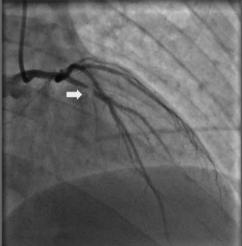

Figure 3. Coronary angiogram showing 99% stenosis of proximal left anterior descending coronary artery (white arrow)

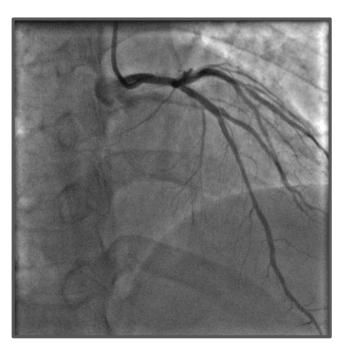

Figure 4. Coronary angiogram showing normal coronary flow in LAD following everolimus eluting stent placement

3. Discussion

HIV is an independent risk factor for major adverse cardiac events including acute myocardial infarctions. Although some risk factors are more common among HIV infected individuals, such as smoking history, these patients are more likely to have non-calcified arterial plaques after adjusting for age, race, and other CAD risk factors [10]. Proposed mechanisms for increased cardiovascular risk in this population are chronic inflammation secondary to viremia, dyslipidemia secondary to antiretroviral therapy, increased macrophage activation leading to plaque erosions, immune dysfunction, and endothelial dysfunction; all these factors increase the risk of atherosclerosis/thrombosis, and the prevalence of traditional cardiovascular risk factors [11,12,13]. Protease inhibitors, commonly prescribed as part of HAART, can also cause dyslipidemia: elevated triglycerides, decreased levels of high-density lipoprotein cholesterol levels, and insulin resistance [14]. Low CD4 may also correlate inversely with acute myocardial infarction (AMI) risk, with one analysis of the North American AIDS Cohort Collaboration on Research and Design finding that patients with a CD4 count less than 100 carried a 2-fold increase in AMI incidence rate compared to those with a CD4 count greater than 500 [15].

Recognition of the subtle ECG changes in Wellens' syndrome is vital to initiating early, urgent intervention to preserve anterior wall myocardium and prevent death, as patients may initially be asymptomatic. While the patient in this case presented with typical angina and was treated successfully with stenting and pharmacological management, seropositive HIV patients have been found to suffer from disparities in standard-of-care management strategies for AMI when compared to seronegative patients [16]. The combination of potentially subclinical, high mortality stenosis and suboptimal care in a population whose CVD risk is underestimated by the traditional risk calculators,

allows for delay diagnosis and worse outcomes in these patients. The aging HIV population, burdened less with end-stage AIDS-defining illnesses due to HAART, requires special consideration by clinicians as to how this chronic condition modulates cardiovascular risk profile [17]. In our patient, the Wellens' syndrome partially resolved likely due to endogenous thrombolysis [18] and antiplatelets that were provided at presentation to the emergency department

4. Conclusion

HIV positive patients can present with premature CAD. The detection of a Wellens's pattern in patients with typical chest pain and cardiovascular risk factors demands prompt attention and early intervention as severe proximal LAD stenosis is likely to be present.

Acknowledgements

This work is supported, in part, by the efforts of Dr.Moro O. Salifu M.D., M.P.H., M.B.A., M.A.C.P., Professor and Chairman of Medicine, State University of New York- Downstate Medical Center through NIH Grant number S21MD012474.

References

- Rhinehardt J, Brady WJ, Perron AD, Mattu A. Electrocardiographic manifestations of Wellens' syndrome. The American journal of emergency medicine. 2002 Nov 1; 20(7): 638-43.
- [2] de Zwaan C, Bär FW, Wellens HJ. Characteristic electrocardiographic pattern indicating a critical stenosis high in left anterior descending coronary artery in patients admitted because of impending myocardial infarction. American heart journal. 1982 Apr 1; 103(4): 730-6.
- [3] de Zwaan C, Bär FW, Janssen JH, Cheriex EC, Dassen WR, Brugada P, Penn OC, Wellens HJ. Angiographic and clinical characteristics of patients with unstable angina showing an ECG pattern indicating critical narrowing of the proximal LAD coronary artery. American heart journal. 1989 Mar 1; 117(3): 657-65.
- [4] Feinstein MJ, Bahiru E, Achenbach C, Longenecker CT, Hsue P, So-Armah K, Freiberg MS, Lloyd-Jones DM. Patterns of cardiovascular mortality for HIV-infected adults in the United States: 1999 to 2013. The American journal of cardiology. 2016 Jan 15; 117(2): 214-20.
- [5] Triant VA, Regan S, Lee H, Sax PE, Meigs JB, Grinspoon SK. Association of immunologic and virologic factors with myocardial infarction rates in a US healthcare system. J Acquir Immune Defic Syndr. 2010; 55(5): 615-9.
- [6] Currier JS, Lundgren JD, Carr A, Klein D, Sabin CA, Sax PE, Schouten JT, Smieja M Working Group 2. Epidemiological evidence for cardiovascular disease in HIV-infected patients and relationship to highly active antiretroviral therapy. Circulation. 2008: 118: e29–e35.
- [7] Di Stolfo G, Mastroianno S, De Luca G, Potenza DR, Marchese N, Vigna C, Fanelli R. A Silent Alarm at Occupational Evaluation Two Months after a Normal Painful ECG: A Case of Wellens' syndrome. Case reports in cardiology. 2015; 2015.
- [8] Tan B, Morales-Mangual C, Zhao D, Khan A, Chadow H. Wellens syndrome in HIV-infected patients: Two case reports. Medicine. 2017 Jun: 96(24).
- [9] Al-Adwan S, Montesano P, Easwar A, Wang X, Duvall W. ALL'S WELL (EN) THAT ENDS WELL: A YOUNG LAD WITH WELLEN SYNDROME. Chest. 2018 Oct 1; 154(4).

- [10] Post WS, Budoff M, Kingsley L, et al. Associations between HIV infection and subclinical coronary atherosclerosis. Ann Intern Med. 2014; 160(7): 458-467.
- [11] Cerrato E, D'Ascenzo F, Biondi-Zoccai G, et al. Acute coronary syndrome in HIV patients: from pathophysiology to clinical practice. Cardiovasc Diagn Ther. 2012; 2(1): 50-55.
- [12] Feinstein MJ, Lloyd-Jones DM. Macrophage Inflammation and Cardiovascular Disease in HIV: Mechanistic Insights and Future Directions. J Infect Dis. 2017; 215(9): 1343-1345.
- [13] Abdulrahman Abutaleb MMJF, MD. Coronary Artery Disease in HIV. 2018. Accessed May 27th, 2019.
- [14] Carr A, Samaras K, Burton S, et al. A syndrome of peripheral lipodystrophy, hyperlipidaemia and insulin resistance in patients receiving HIV protease inhibitors. AIDS. 1998; 12(7): F51-58.
- [15] Drozd DR, Kitahata MM, Althoff KN, et al. Increased Risk of Myocardial Infarction in HIV-Infected Individuals in North America Compared With the General Population. J Acquir Immune Defic Syndr. 2017; 75(5): 568-576.
- [16] Pearce D, Ani C, Espinosa-Silva Y, Clark R, Fatima K, Rahman M, Diebolt E, Ovbiagele B. Comparison of in-hospital mortality from acute myocardial infarction in HIV sero-positive versus sero-negative individuals. Am J Cardiol. 2012; 110: 1078-1084.
- [17] High KP, Brennan-Ing M, Clifford DB, et al. HIV and aging: state of knowledge and areas of critical need for research. A report to the NIH Office of AIDS Research by the HIV and Aging Working Group. J Acquir Immune Defic Syndr. 2012; 60 Suppl 1(Suppl 1): S1-S18.
- [18] Barrabés JA, Galian L. Endogenous thrombolysis: a hidden player in acute coronary syndromes?



© The Author(s) 2019. This article is an open access article distributed under the terms and conditions of the Creative Commons Attribution (CC BY) license (http://creativecommons.org/licenses/by/4.0/).