

Huge Interatrial Septum Aneurysm

Pramod Theetha Kariyanna^{1,*}, Apoorva Jayarangaiah², Robert Adrah³, Abhishek Sharma⁴

¹Department of Internal Medicine, State University of new York, Downstate Medical Center, U.S.A.
²Department of Internal Medicine, Marshfield Clinic- St Joseph Hospital, Marshfield, Wisconsin, U.S.A.
³Department of Internal Medicine, Brookdale University Hospital and Medical center, Brooklyn, New York, U.S.A.
⁴Division of Cardiology, Department of Internal Medicine, State University of New York, Downstate Medical center, Brooklyn, New York, New York, U.S.A.

*Corresponding author: drtkpram@gmail.com

Abstract Atrial septum aneurysm (ASA) is a saccular aneurysm of the interatrial septum, bulging into either atrium during the cardiac cycle. It is mostly congenital in natures and is often associated with patent foramen ovale (PFO). ASA is increasingly gaining attention as a possible cause of cryptogenic stroke. We here present a case of ASA in an elderly female in whom ASA possibly contributed to atrial fibrillation and mitral valvular prolapse; she denied any thromboembolic event. Transesophageal echocardiography remains the imaging modality of choice for diagnosis of ASA. Management guidelines for initiation of antiplatelet therapy, anticoagulation and the need for endovascular or surgical closure of associated PFO are lacking.

Keywords: atrial septum aneurysm, patent foramen ovale, stroke, transesophagel echocardiography

Cite This Article: Pramod Theetha Kariyanna, Apoorva Jayarangaiah, Robert Adrah, and Abhishek Sharma, "Huge Interatrial Septum Aneurysm." *American Journal of Medical Case Reports*, vol. 4, no. 3 (2016): 111-114. doi: 10.12691/ajmcr-4-3-10.

1. Introduction

Atrial septum aneurysm (ASA) is a rare clinical entity where interatrial septum bulges as a saccular aneurysms into either or both the atria during cardiac cycle. Most of the reported ASA are congenital, though acquired cases have been reported. ASA is often associated with other congenital cardiac abnormalities including patent foramen ovale (PFO). ASA is attributed in cardiogenic stroke, cardiac arrhythmias, migraine and mitral valvular prolapse. We here a present a case of 95 year old lady with huge type 1R ASA with PFO that was incidentally detected on transthoracic echocardiography. Atrial fibrillation in the patient be partly attributed to ASA; she never had any cardioembolic episodes. Transesophgeal echocardiography is the imaging modality of choice for the diagnosis of ASA. Guidelines on management of ASA with or without complications are lacking. Use of antiplatelet therapy with or without anticoagulation (warfarin) and surgical closure or endovasular closure of an associated PFO are the available treatment options.

2. Case Presentation

A 95 year-old-women with a past medical history of hypertension, hypothyroidism, allergic rhinitis, Alzheimer's dementia, pulmonary hypertension, atrial fibrillation, mild to moderate mitral regurgitation and mild tricuspid regurgitation presented with worsening bilateral lower extremity swelling. History of present illness was limited by patients dementia. On arrival she was not in any distress, vitals were stable and physical examination was significant for systolic murmurs in mitral and tricuspid area, rales heard in in infrascapular area bilaterally, lower extremity edema till knees associated with scaling and hyperpigmentation of the knees were noted. Laboratory investigations were significant for an elevated D-Dimer level (3630 ng/ml) a computed tomography angiography of the chest rule out pulmonary embolism and venous duplex ultrasonography of bilateral lower extremity ruled out deep vein thrombosis. Chest radiography was significant for cardiomegaly and pulmonary congestion. EKG revealed normal sinus rhythm and left bundle branch block. Troponin levels trended were not elevated. A transthoracic echocardiography obtained revealed a giant interatrial septal aneurysm within the right atrial cavity (Figure 1). Following injection of agitated saline contrast via a peripheral vein, a moderate to large number of microbubbles entered the left atrium, consistent with the presence of a right to left shunt across a patent foramen ovale and/or small atrial septal defect (Figure 2). Colorflow Doppler evaluation revealed a trivial left to right shunt across a tiny secundum defect. diffuse left ventricular hypokinesia with an ejection fraction of 25-30%, right atrium and right ventricle were dilated and pulmonary artery systolic pressure was elevated (60 mm of Hg).

3. Discussion

Atrial septum aneurysm (ASA) is a rare cardiac clinical entity that was first reported by Lang and Posselt in 1934. ASA is characterized by bulging of interatrial septum into either or both atria during the cardiac cycle [1]. The prevalence of ASA in autopsies is 1% and the prevalence in transesophageal echocardiography studies in unselected patients ranges from 2 to 10% [2]. Most of the reported cases of ASA are detected incidentally and majority of the reported cases are congenital in nature. Though rare, increase in atrial pressures can result in development of ASA [3]. ASA is associated with congenital cardiac abnormalities such as patent foramen ovale (PFO) [4], atrial septal defect [3], mitral valvular prolapse [5,6], tricuspid valvular prolapse, marfan's syndrome, sinus of valsalva aneurysm and aortic dissection [7].

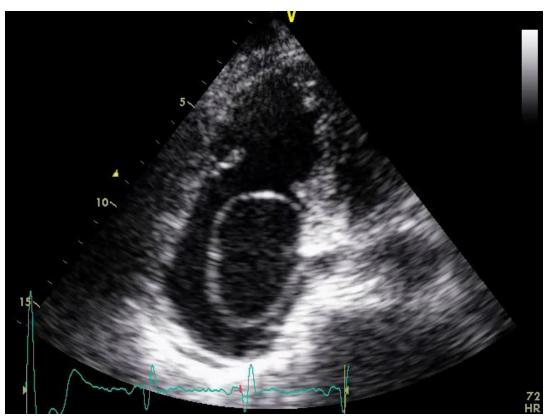

Figure 1. Large ASA bulging into right atrium (type 1R) as seen in transthoracic echocardiography

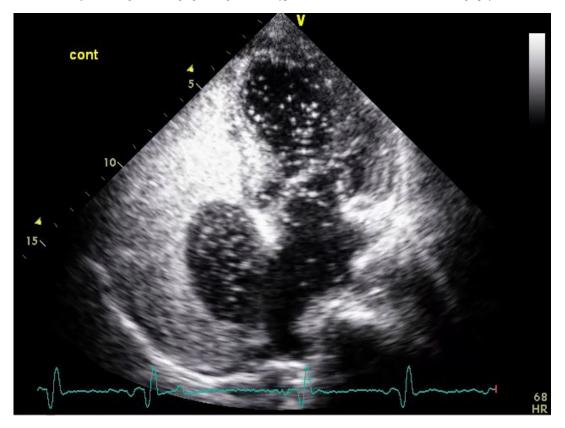

Figure 2. Microbubbles entered the left atrium, consistent with the presence of a right to left shunt across a patent foramen ovale and/or small atrial septal defect

Most reported cases of ASA are incidental findings [3]. ASA is increasing gaining clinical significance as it is attributed cardio-embolic stroke [8], atrial arrhythmias, ventricular arrhythmias [9,10], and migraines with aura [11] and MVP [5,6]. 70% of the patients with ASA have patent foramen ovale and the two together increase the risk of stroke by 33-folds [12]. Despite aspirin therapy patients with both ASA and PFO are at increased risk of recurrent stroke as compared to patients without either of these abnormalities [13]. The mechanisms that lead to increased risk of stroke in patients with ASA are: i) paradoxical embolism a venous thrombus through an associated PFO, ii) embolism of thrombus formed in ASA, iii) associated atrial arrhythmias that increase the risk of clot formation [14] and iv) any perforations that develop in ASA can result in paradoxical embolism [15]. ASA >5mm in thickness have a greater association with stroke; thickness in such cases represent thrombus in ASA [8]. Atrial repolarization delay due to ASA is attributed in the development of atrial fibrillation [16]. Patients with ASA are known to be at increased risk of ventricular tachycardia, though it is not clear if such arrhythmia are solely due to ASA or associated cardiac abnormalities [8]. The increased risk of migraine in patients with ASA is attributed to shunting of vasoactive substances from venous circulation to systemic arterial circulation through PFA [17]. The redundancy of subendocardial tissue in ASA also partly explains its association with MVP [10].

Echocardiography is the imaging modality of choice for ASA diagnosis; transesophageal echocardiography is more sensitive than transthoracic echocardiography [18]. Computed tomography [19] and contrast enhanced dynamic magnetic resonance imaging with valsalva [20] are other imaging modalities used in diagnosis of ASA. Based on the direction and movement of ASA Olivares-Reyes et al. proposed a new classification, the same has been tabulated in Table 1 [2]. Clear guidelines on regarding management of ASA are lacking; incidentally found ASA without any symptoms do not need any treatment. Though debate continues on antiplatelet therapy with aspirin alone versus oral anticoagulation therapy with warfarin in patients with PFO, no significant difference in primary end points of recurrent stroke or death at the end of 2 years was observed in aspirin alone versus warfarin alone treated groups [21]. Newer percutaneous transcutaneous closure devices have a PFO closure rates ranging from 65 to 100% [22,23]. Following the placement of percutaneous transcutaneous closure device the risk of recurrent embolic or neurological event lasted from 0 to 3.8% per year [24]. Conflicting results exist regarding the efficacy of surgical closure of PFO. A metaanalysis established superiority of PFO surgical closure over antiplatelet therapy alone [25]. Another study established the safety of PFO surgical closure but it did not establish the superiority of the same over medical therapy [26]. Devuyst et al. in their study demonstrated that in patients with ASA with PFO surgical closure is beneficial; no recurrence of stroke or transient ischemic attack was noted at the end of two year follow up period during which patients were not on antithrombotic therapy [27].

The patient we present here had 1R type of ASA. She had no prior thromboembolic events or migraine. It is unclear if the mitral regurgitation is an incidental finding or if the same let to elevated left atrial pressures and hence ASA. Also atrial fibrillation may be comorbid condition or secondary to ASA.

 Table 1. Olivares-Reyes et. classification of ASA based on the direction and movement of ASA

ASA type	Description
Type 1R	Bulging of ASA into right atrium only
Type 2L	Bulging of ASA into left atrium only
Type 3RL	Major excursion bulges into the right atrium and the lesser excursion bulges towards the left
Type 4LR	Major excursion bulges into the left atrium and the lesser excursion bulges towards the right
Type 5	ASA movement is bidirectional and eqidistant to both atria during the cardiorespiratory cycle

References

- Lang FJ, Posselt A. Aneurrysmatische vorwolburg der fossa ovalis in den linken vorhof, Wiener Medizinische Wochenschrift. 1934; 84:392-396.
- [2] Olivares-Reyes A, Chan S, Lazar EJ. Atrial septal aneurysms: A new classification in two-hundred five adults. J Am Soc Echocardiogr. 1997;10: 644-656.
- [3] Hanley PC, Tajik AJ, Hynes JK, Edwards WD, Reeder GS, Hagler DJ, Seward JB. Diagnosis and classification of atrial septal aneurysm by two-dimensional echocardiography: report of 80 consecutive cases. J Am Coll Cardiol. 1985;6:1370-1382.
- [4] Silver MD, Dorsey JS. Aneurysms of the septum primum in adults. Arch Pathol Lab Med. 1978;102:62-65.
- [5] Iliceto S, Papa A, Sorino M, Rizzon P. Combined atrial septal aneurysm and mitral valve prolapse: detection by two-dimensional echocardiography. Am J Cardiol. 1984;54:1151-1154.
- [6] Rahko PS, Xu QB. Increased prevalence of atrial septal aneurysm in mitral valve prolapse. Am J Cardiol. 1990;66:253-257.
- [7] Mugge A, Daniel WG, Angermann C, Spes C, Khandheria BK, Kronzon I, Freedberg RS, Keren A, Denning K, Engberding R. Atrial septal aneurysm in adult patients: A multicenter study using transthoracic and transesophageal echocardiography. Circulation. 1995;91(11): 2785-92.
- [8] Mattioli AV, Aquilina M, Oldani A, et al. Frequency of atrial septal aneurysm in patients with recent stroke: Preliminary results from a multicenter study. Clin Cardiol.2001;24:297-300.
- [9] Morelli S, Voci P, Morabito G, et al. Atrial septal aneurysm and cardiac arrhythmias.Int J Cardiol. 1995;49:257-265.
- [10] Belkin RN, Kisslo J. Atrial septal aneurysm: Recognition and clinical relevance. Am Heart J. 1990;120:948-957
- [11] Carerj S, Narborne MC, Zito C, et al. Prevalence of atrial septal aneurysm in patients with migraine: An echo cardiographic study. Headache. 2003;43:725-728.
- [12] Cabanes L, Mas JL, Cohen A, et al. Atrial septal aneurysm and patent foramen ovale as risk factors for cryptogenic stroke in patients less than 55 years of age. A study using transesophageal echocardiography. Stroke.1993;24:1865-1873.
- [13] Mas J, Arquizan C, Lamy C, et al. Recurrent cerebrovascular events associated with patent foramen ovale, atrial septal aneurysm, or both. N Engl J Med. 2001;345:1740-1746.
- [14] Lamy C, Giannesini C, Zuber M, et al. Clinical and Imaging findings in cryptogenic stroke patients with and without patent foramen ovale: The PFO-ASA Study. Stroke. 2002;33:706-711.
- [15] Ewert P, Berger F, Vogel M, et al. Morphology of perforated atrial septal aneurysm suitable for closure by transcatheter device placement. Heart. 2000;84:327-331.
- [16] M. Janion and J. Kurzawski, "Atrial fibrillation in patients with atrial septal aneurysm," Cardiology Journal. 2-7; 14(6), 580–584.
- [17] Wilmhurst PT, Nightingale S, Walsh KP, Morrison WL. Effect on migraine of closure of cardiac right-to-left shunts to prevent recurrence of decompression illness or stroke or for haemodynamic reasons. Lancet. 2000;356:1648-1651.
- [18] Pearson AC, Nagelhout D, Castello R, Gomez CR, Labovitz AJ. Atrial septal aneurysm and stroke: a transesophageal echocardiographic study. J Am Coll Cardiol. 1991;18:1223-1229.
- [19] Hur J, Kim YJ, Lee HJ, Ha JW, Heo JH, Choi EY, Shim CY, Kim H, Nam JE, Choe KO. Cardiac Computed Tomographic

- [20] Angiography for Detection of Cardiac Sources of Embolism in Stroke Patients, Stroke. 2009; 40(6): 2073-2078.
- [21] Saremi F, Channual S,Raney A, Gurudevan SV, Narula J, S. Fowler, A. Abolhoda, and J. C. Milliken. Imaging of Patent Foramen Ovale with 64-Section Multidetector CT Radiology, November 1, 2008; 249(2): 483-492.
- [22] Bogousslavsky J, Garazi S, Jeanrenaud X, Aebischer N, Van Melle G. Stroke recurrence in patients with patent foramen ovale: the Lausanne Study. Lausanne Stroke with Paradoxal Embolism Study Group, Neurology. 1996; 46(5):1301-5.
- [23] Martin F, Sanchez P L, Doherty E. et al Percutaneous transcatheter closure of foramen ovale in patients with paradoxical embolism, Circulation. 2002;106:1121-1126.
- [24] Rao PS, Berger F, Rey C, for the International Buttoned Device Trial Group et al Results of transvenous occlusion of secundum atrial septal defects with the fourth generation buttoned device:

comparison with first, second, third generation devices. J Am Coll Cardiol. 200;36:583-592.

- [25] Hung J, Landzberg MJ, Jenkins KJ. Closure of patent foramen ovale for paradoxical emboli: intermediate - term risk of recurrent neurological events following transcatheter device placement. J Am Coll Cardiol. 2000;35:1311-1316.
- [26] Homma S, Di Tullio MR, Sacco RL. Surgical closure of patent foramen ovale in cryptogenic stroke patients. Stroke 1997;28:2376-2381.
- [27] Orgera M A, O'Malley PG, Taylor A J. Secondary prevention of cerebral ischaemia in patent foramen ovale: systemic review and meta - analysis. South Med J. 2001;94:699-703.703.
- [28] Devuyst G, Bogousslavsky J, Ruchat P. Prognosis after stroke followed by surgical closure of patent foramen ovale: a prospective follow - up study with brain MRI and simultaneous transesophageal and transcranial Doppler ultrasound. Neurology. 1996;47:1162-1166.