

Vulvar Lipoma-A Rare Case Report

Hasija Shweta, Khoiwal Susheela, Bilwal Bharat^{*}

Obstetrics.and Gynecology, R.N.T Medical College, Udaipur (Rajasthan), India *Corresponding author: shwetadoc20@gmail.com.

Abstract Lipomas are the most common benign tumor of soft tissues. Lipomas are usually soft, fluctuant, painless, subcutaneous lump measuring from 2-20cm diameter. However conventional lipomas have been reported, lipoma of vulva is a rare occurrence and very few cases have been reported in literature. We present a case of vulvar lipoma in 58 year old woman.

Keywords: lipoma, vulva

Cite This Article: Hasija Shweta, Khoiwal Susheela, and Bilwal Bharat, "Vulvar Lipoma-A Rare Case Report." *American Journal of Medical Case Reports*, vol. 3, no. 12 (2015): 413-414. doi: 10.12691/ajmcr-3-12-8.

1. Introduction

Lipoma are widely disseminated benign mesenchymal neoplasm commonly found over the neck and upper back, shoulders abdomen, buttocks and proximal portion of extremities[1]. Vulval localization are rare and very few cases have been reported [2,3]. In this case we report the case of large vulvar lipoma in a 58 year old female.

2. Case Report

A 58 year old female presented to us with a painless and slow growing left vulvar mass that evolved over 10 years which was causing discomfort while walking. She ignored the mass for long period as she was uncomfortable to reveal her private area and someone told her the mass is of some dreadful disease. On examination there was a soft mass around 8*9 cm which was freely mobile. However there was no visible cough impulse or inguinal lymphadenopathy or any other swelling in the body. Her previous menstrual history and obstetrical history was unremarkable. She has a history of diabetes mellitus and hypertension for last 25 years was on insulin and antihypertensive medication. Ultrasound revealed fatty mass of around 8.3*9.3 cm arising from left vulvar region to exterior. FNAC confirmed the diagnosis. Excision was done under the saddle block. Wound was closed primarily with removal of excess skin. A reactionary haemorrhage occurred which was managed consequently. Histopathology evaluation showed an encapsulated tumor of size 9*8*5 cm composed of granules of mature adipocytes confirming to be lipoma. Patient was discharged on 5th postoperative day.

3. Discussion

Lipoma are most common soft tissue tumour. These slow growing, benign fatty tumors form soft lobulated masses enclosed by a thin fibrous capsule. Common sites are upper back, neck, abdomen [1]. Lipoma occur in 1% of population [1]. Very few cases of vulvar lipoma has been reported in literature [2,4,5,6,7,8]. Exact etiology for lipoma development is not known but there are speculation regarding potential link between trauma and lipoma formation or increase in size. It has also been suggested that trauma induce cytokines release triggers pre adipocyte differentiation and maturation[9]. While the exact etiology of lipoma remain uncertain, an association with gene rearrangement of chromosome 12 has been establish in cases of solitary lipomas, as has an abnormality in HMGA2LPP fusion gene [10]. Diagnostic imaging with CT, MRI and Ultrasound are useful to asses the characteristic of these tumors and differentiate them from cysts and also to exclude further pelvic involvement [11]. Vulvar lipoma needs to be differentiated from liposarcoma. Preoperative biopsy or MRI is helpful [12]. Complete surgical excision with the capsule is advocated to prevent local recurrence in case of lipoma, while wide local excision will be required for liposarcoma.

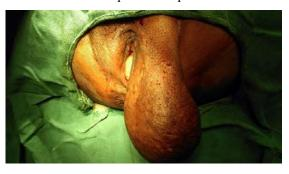

Figure 1. (Mass arising from left labia majora around 9*8*7 cm).

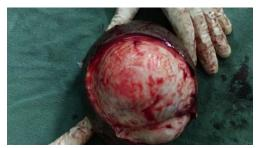

Figure 2. Photograph of excised specimen

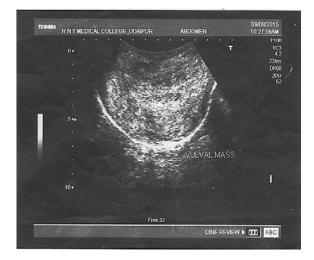

Figure 3. Ultrasound image showing vulvar mass around 9*8 *7 cm

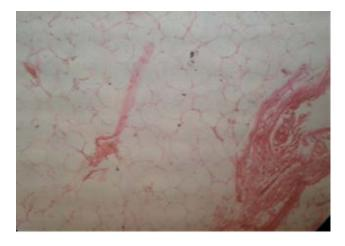

Figure 4. Histopathology slide showing adipocytes

Table 1. Cases of vulvar lipomas reported in literature			
Age of patient (Yr)	Duration	Site	Size (cm)
35 years	10 years	Right labia majora	10
7months	7months	Right labia majora	3.5 5.5 3.5
5months	5months	Preputium Clitoridis	Unknown
52 years	Unknown	Right labia majora	17 13 7
35years	6 months	Left labia majora 4 4	
17 years	12 months	Right labia majora	8.2 5.2 3.8
40 years	2 years	Right labia majora	4.5 3.5
30 years	2 years	Right labia majora 15 x 6 cm	
27 years	1 year	Left labia majora	6 cm
58 years	10 years	Left labia majora	98
	Age of patient (Yr)35 years7months5months52 years35years17 years40 years30 years27 years	Age of patient (Yr)Duration35 years10 years7months7months5months5months52 yearsUnknown35years6 months17 years12 months40 years2 years30 years2 years27 years1year	Age of patient (Yr)DurationSite35 years10 yearsRight labia majora7months7monthsRight labia majora5months5monthsPreputium Clitoridis52 yearsUnknownRight labia majora35years6 monthsLeft labia majora 4 417 years12 monthsRight labia majora40 years2 yearsRight labia majora30 years2 yearsRight labia majora 15 x 6 cm27 years1yearLeft labia majora

4. Conclusion

Vulvar lipoma is extremely rare. Very few cases has been reported in literature. Treatment is adequate surgical excision. Confirmation by histopathology is mandatory to exclude malignancy.

References

- [1] Todd A Nickloes, DO Daniel, D Sutphin, MD, Klaus Radebold, MD, PhD,15 Jan 2009
- http://emedicine.medscape.com/article/191233-overview acessed on 23 August 2009.
- Large Vulvar Lipoma in an Adolescent:A case report Jung Hoon [2] Lee and Seung Moon Chung J Korean Med Sci 2008;23(4): 744-746.
- Jourjan R, Dohan A, Brouland JP, Guerreche Y, Fazel A, Soyer P, [3] Angiolipoma of labia majora.MR imaging findings with histopath correlation. clin imaging 2013,37:965-968.
- [4] De Lima Filho OA, Cogliati AO, Reitzfeld G, Lipoma of the vulva. Rev Paul Med 1969;75:165-76.

Fukamizu H, Matsuoto K, Inoue K, Moriguchi T. Large vulvar [5] lipoma. Arch Dermatol 1982;118:447.

- [6] Van Glabeke E, Audry G, Hervet F, Josset P, Gruner M. Lipoma of the preputium clitoridis in neonate.an exceptional abnormality different from ambiguous genitalia. Pediatr Surg int 1999:15: 147-8.
- [7] Kehagias DT, Smyrniotis VE, Karvounis EE, Gouliamos AD, Creatsas G. Large lipoma of the vulva. Eur J Obstet Gynecol Reprod Biol 1999 84:5-6.
- [8] Agarwal U, Dahiya P, Sangwan k. Vulval lipoma a rare occurrence. Arch Gynecol Obstet2004;270:59-60.
- [9] Signorini M, Campiglio GL. Posttraumatic Lipomas: where do they really come from? Plast Reconstr Surg 1998; 699-705.
- [10] Italiano A, Ebran N, Attias R, et al. NFIB rearrangement in superficial, retroperitoneal and colonic lipomas with abberations involving chromosome band 9p22.Genes chromosomes cancer 2008;47(11)971-7.
- [11] Sherer DM, Gorelick C, Wagreich A et. al. sonographic findings of a large vulvar lipoma. Ultrasound Obstet Gynecol 2007; 30 780-787.
- [12] Einarsdoittir H, Soderlund V, Larsson O, Mandahl N, Bauer HC.110 subfacial lipomatous tumors.MR and CT findings versus histopathological diagnosis and cytogenetic analysis. Acta Radiol 1999;40:603-9.